

Embryonic death and abortion in goats caused by ingestion of *Amorimia septentrionalis*¹

Layze C.A. da Silva^{2*}, Danielle A. do N. Pessoa², José R.G. Lopes², José R.S. dos Santos², Robério G. Olinda² and Franklin Riet-Correa³

ABSTRACT- Silva L.C.A., Pessoa D.A.N., Lopes R.G., Santos J.R.S., Olinda R.G. & Riet-Correa F. 2017. **Embryonic death and abortion in goats caused by ingestion of *Amorimia septentrionalis*.** *Pesquisa Veterinária Brasileira* 37(12):1401-1404. Departamento de Microbiologia Veterinária e Departamento de Patologia Veterinária, Universidade Federal de Campina Grande, Av. Universitária s/n, Bairro Santa Cecília, Patos, PB 58700-970, Brazil. E-mail: layze.cilmara@hotmail.com

Amorimia spp. are sodium monofluoroacetate (MFA) containing plants causing sudden death in ruminants. In a previous study, *Amorimia rigida* caused abortion in one of the five pregnant sheep that received the plant suggesting that it may cause reproductive losses. This work aimed to study the embryotoxic and fetotoxic effects of *Amorimia septentrionalis* in goats in the Brazilian northeastern semi-arid region. The effects of *A. septentrionalis* on pregnancy were studied in 16 goats, divided into four groups according to their gestational period. In Groups 1, 2 and 3 the administration of *A. septentrionalis* at the daily dose of 5g of leaves per kg body weight was started on the 18th, 36th and 93th days of gestation, respectively. Goats from Group 4 did not ingest the plant. When the goats presented severe signs of poisoning the administration of the plant was suspended. Groups 1, 2 and 3 ingested the plant for 7.25±2.87, 9.25±2.21 and 12.50±0.57 days, respectively. All the goats recovered 7-12 days after the end of the administration of the plant. In Group 1, all the goats had embryonic death 6.25±3.59 days after the end of the ingestion of the plant. In Group 2, three goats aborted at 53, 54 and 78 days of gestation. Two goats from Group 3 gave birth normally and the other two aborted at 114 and 111 days of gestation. It is concluded that *Amorimia septentrionalis* is a sodium monofluoroacetate-containing plant that causes embryonic deaths and abortions in goats that ingest non-lethal doses of the plant.

INDEX TERMS: Poisonous plants, abortion, goats, *Amorimia septentrionalis*, plant poisoning, embryonic losses, sodium monofluoroacetate.

RESUMO.- [Mortalidade embrionária e abortos em cabras causados pela ingestão de *Amorimia septentrionalis*.] *Amorimia* spp. são plantas que contêm monofluoroacetato de sódio (MFA), responsáveis por causar morte súbita em ruminantes. Em estudo prévio, *Amorimia rigida* causou aborto em uma de cinco ovelhas prenhas que receberam a planta, sugerindo que pode causar perdas reprodutivas. Este trabalho teve como objetivo estudar os efeitos embriotóxicos e fetotóxicos de *Amorimia septentrionalis* em caprinos na região

semi-árida nordestina brasileira. Os efeitos de *A. septentrionalis* na prenhez foram estudados em 16 cabras, divididos em quatro grupos de acordo com seu período gestacional. Nos grupos 1, 2 e 3 a administração de *A. septentrionalis* foi diária, na dose de 5g de folhas por kg de peso corporal, iniciada nos dias 18, 36 e 93 da gestação, respectivamente. As cabras do grupo 4 não ingeriram a planta. Quando as cabras apresentavam sinais severos de intoxicação suspendia-se a administração da planta. Os grupos 1, 2 e 3 ingeriram a planta por 7,25±2,87, 9,25±2,21 e 12,50±0,57 dias, respectivamente. Todas as cabras se recuperaram 7-12 dias após o final da administração da planta. No grupo 1, todas as cabras apresentaram quadros de mortalidade embrionária 6,25±3,59 dias após o término da ingestão da planta. No grupo 2, três cabras abortaram aos 53, 54 e 78 dias de gestação. Duas cabras do Grupo 3 deram à luz normalmente e as outras duas aborta-

¹ Received on March 27, 2017.

Accepted for publication on April 28, 2017.

² Departamento de Microbiologia Veterinária e Departamento de Patologia Veterinária, Universidade Federal de Campina Grande (UFCG), Patos, PB 58700-000, Brazil *Corresponding author: layze.cilmara@hotmail.com

³ National Institute of Agricultural Research (INIA), La Estanzuela, Caisilla de Correo, 68033 Colonia, Uruguay.

ram aos 114 e 111 dias de gestação. Conclui-se que *Amorimia septentrionalis* é uma planta que contém monofluoroacetato de sódio e pode ocasionar mortes embrionárias e abortos em cabras que ingerem doses não letais da planta.

TERMOS DE INDEXAÇÃO: Plantas tóxicas, aborto, caprinos, *Amorimia septentrionalis*, intoxicação por planta, perdas embrionárias, monofluoroacetato de sódio.

INTRODUCTION

In Brazil, several toxic plant species are responsible for causing abortion in ruminants including *Aspidosperma pyrifolium*, *Ateleia glazioviana*, *Enterobolium contortisiliquum*, *Stryphnodendron coriaceum*, *Stryphnodendron obovatum*, *Stryphnodendron fissuratum*, *Tetrapteryx acutifolia*, and *Tetrapteryx multiglandulosa* (Riet-Correa et al. 2011). In addition to abortions, some plant species may cause embryonic death and malformations including *Mimosa tenuiflora* (Pimentel et al. 2007, Dantas et al. 2012) and *Caesalpinia pyramidalis* (Reis et al. 2016).

The monofluoroacetate (MFA) containing plant *Amorimia septentrionalis* is responsible for causing sudden death associated with exercise in goats, sheep and cattle. In Brazil the MFA-containing plants, including *Palicourea* spp. and *Arrabidaea* spp., cause nearly 500.000 cattle deaths annually (Pessoa et al. 2013). In a recent study, *A. rigida* caused abortion in one of the five pregnant sheep that received the plant (Vasconcelos et al. 2008) suggesting that it may cause reproductive losses. This work aimed to study the embryotoxic and fetotoxic effects of *A. septentrionalis* in goats in the Brazilian northeastern semi-arid region.

MATERIALS AND METHODS

Sixteen crossbred goats were divided into 4 groups of 4 animals each. The goats were submitted to ultra-sonographic examination for the negative diagnosis of gestation. After that, they were hosted in two stalls with 8 goats and one buck each for breeding purposes. Each male was marked with red paint on the chest and when the goats were marked, the mating date was registered. After mating, ultra-sonographic examination was carried out twice a week to confirm the gestation. After being pregnant, the goats were hosted in individual stalls and randomly distributed into one of the four experimental groups.

In Groups 1, 2 and 3 the administration of *Amorimia septentrionalis* was started on the 18th (organogenesis phase), 36th (fetal phase) and 93th days of gestation, respectively. The green leaves were administered daily at the dose of 5g per kg body weight (g/kg). To the goats that did not ingest the plant voluntarily, the plant was administered orally by putting small amounts of leaves on their mouth. When the goats presented severe signs of intoxication (jugular engorgement, venous pulse, obtundation, reluctance to move, muscular tremors, motor incoordination, vocalization and sternal recumbence) the administration of the plant was suspended. The goats from Group 4 (control) did not receive the plant during pregnancy.

Amorimia septentrionalis was collected in the municipality of Teixeira (S 7°12.24' O 37°15.11'; altitude of 749m), located in the State of Paraíba. The average concentration of monofluoroacetate (MFA) determined in 20 samples of the plant was of 0.002±0.0009% (Lee et al. 2012).

In all the experimental period, before the administration of the plant, the goats were observed and the cardiac and respira-

tory frequency, ruminal movement and the rectal temperature were measured. After the administration of the plant, the goats were moved around for 10 minutes and after the exercise, a new measuring of the previously mentioned parameters was carried.

In cases of abortion, the blood serum of the goats was tested for *Brucella* sp. using the plate agglutination technique with buffered acidified antigen (Card-test) and for the detection of Anti-*Toxoplasma gondii* antibodies by the indirect immunofluorescence test (IIFT), using the dilution of 1:64 as a cutting point (Camargo 1974). These tests were carried out in paired samples; the first after the confirmation of the abortion and the second 15 days after. For the identification of *T. gondii*, samples of the brain, lung, and placenta of the aborted animals were inoculated in rats (Dubey 1998). Necropsies were performed on the aborted fetuses. For histopathology examination, samples of the brain and organs of the abdominal and thoracic cavities were fixed in 10% buffered formalin, routinely processed for histology, and stained by the hematoxylin and eosin (HE) technique. This experiment was approved by the ethics committee on animal experimentation at the Federal University of Campina Grande (Protocol CEP 69-2013).

RESULTS

The goats of Group 1 developed mild clinical signs (tachycardia and tachypnea) after 2.75±0.95 days of plant consumption. After 7.25±2.87 days, the clinical signs become severe and the plant administration was suspended. The consumption of *A. septentrionalis* was of 36.25±14.36g/kg. Embryonic death was verified in all the goats, 6.25±3.59 days after the end of the ingestion of the plant. The gestational age of the embryos was of 31.5±3.51 days.

In Group 2, the goats presented mild clinical signs of intoxication 4±1.15 days after starting of the administration of the plant. The administration was suspended when the signs became severe (9.25±2.21 days). The consumption of *A. septentrionalis* was of 46.25±11.08g/kg. Three goats aborted one kid each on the 53th, 54th and 78th days of gestation, 15.66±12.5 days after the end of the ingestion of the plant. One goat gave birth to a full-term healthy kid. The goats of Group 3 developed mild clinical signs of intoxication 8±1.41 days after starting the ingestion of *A. septentrionalis*. The plant administration was stopped on day 12.5±0.57 when clinical signs became severe, after the consumption of 62.5±2.88g/kg. Two goats gave birth to full-term viable kids and the other two aborted (a goat aborted a fetus on day 114 of gestation and another goats aborted two fetuses on day 111 of gestation). All goats from Groups 1-3 recovered from the clinical signs and reproductive disorders. In the goats of Group 4 (control) any reproductive disorder was observed during the gestational period and the goats gave birth to full-term healthy kids. Three goats gave birth one kid each and the others kidded two kids each. Details on the amount of *A. septentrionalis* ingested, beginning and duration of the clinical signs and occurrence of embryonic death or abortion in goats of the four groups are in Table 1 and Figure 1.

At necropsy of the fetuses from Groups 1 and 2 there were paleness of the mucosae and hairless skin. The fetuses showed a mild degree of autolysis with mild amounts of reddish liquid in the thoracic and abdominal cavities. The lungs were diffusely pale and with a shiny pleural surface. The liver was enlarged and diffusely pale. The heart

Table 1. Gestational age, amount of *Amorimia septentrionalis* ingested, beginning and duration of the clinical signs and occurrence of embryonic death or abortion in goats of Groups 1, 2, 3 and 4 (control)

Group\Goat	Gestational day at the start of the ingestion	Plant ingestion		Clinical signs		Outcome
		Days of ingestion	Total dose g\kg	Onset (day)	Duration (days)	Day of abortion or embryonic death
Group 1						
Goat 1	18	9	45	22	5	34
Goat 2	18	3	15	20	5	29
Goat 3	18	8	40	21	7	35
Goat 4	18	9	45	20	7	28
Group 2						
Goat 5	36	10	50	41	5	53
Goat 6	36	8	40	41	6	54
Goat 7	36	12	60	39	7	78
Goat 8	36	7	35	39	5	Kidded normally
Group 3						
Goat 9	93	12	60	100	6	Kidded normally
Goat 10	93	13	65	101	7	Kidded normally
Goat 11	93	13	65	103	8	114
Goat 12	93	12	60	100	6	111
Group 4						
Goat 13		Control	Kidded normally			
Goat 14		Control	Kidded normally			
Goat 15		Control	Kidded normally			
Goat 16		Control	Kidded normally			



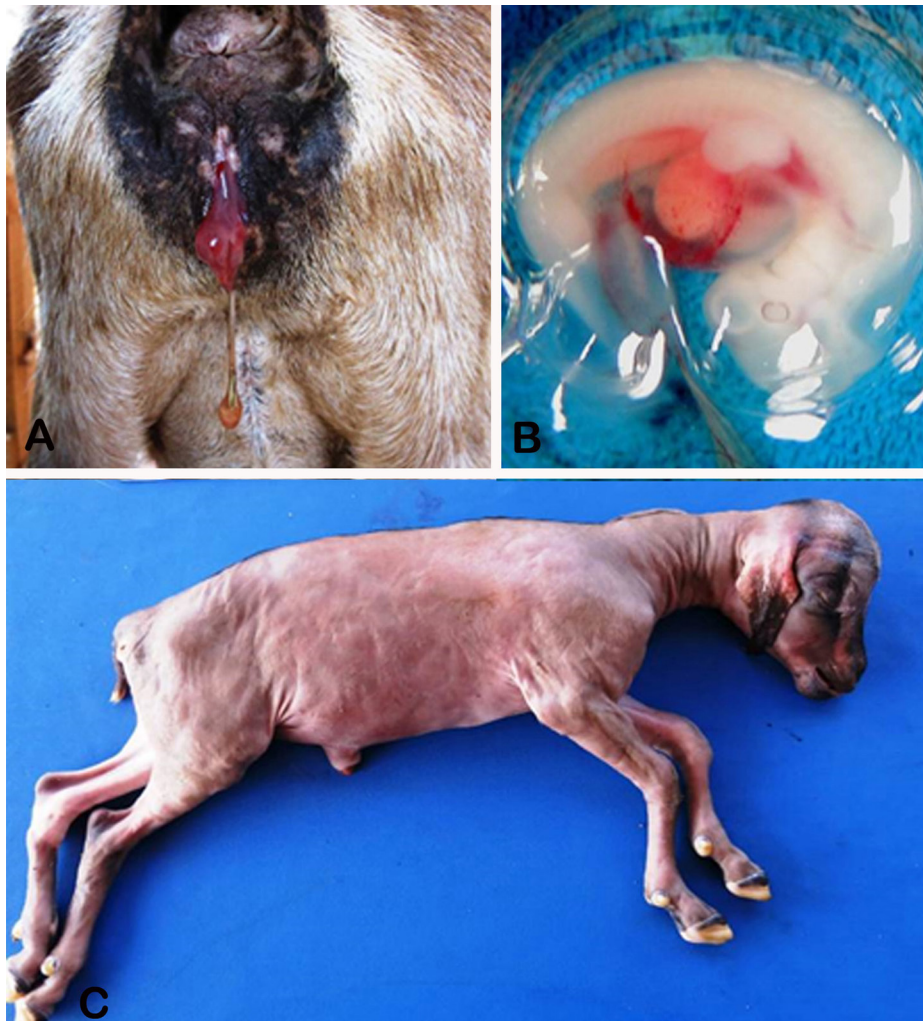

Fig.1. (A) Goat 3 showing embryonic loss on day 35 of gestation, after the consumption of *Amorimia septentrionalis* from day 18th to day 25th of gestation. (B) A 29-day-old embryo prevented from Goat 2. (C) A 111-day-old fetus aborted by Goat 12.

presented a discreet pallor in the epicardial surface and in the brain there was hyperemia of the leptomeninges. Lesions were not observed in other organs. On the histology, the lungs had moderate pulmonary edema and congestion. The liver showed moderate diffuse hepatocellular degeneration. A diffuse congestion was observed in the brain.

The serological tests of the goats for brucellosis and toxoplasmosis were negative, and *T. gondii* was not isolated in the mice inoculated with tissue samples from the fetuses.

DISCUSSION

Amorimia septentrionalis poisoning causes sudden death, with clinical signs triggered by exercise in ruminants (Tokarnia et al. 2012). It has been also associated with cardiac fibrosis in bovines (Albuquerque et al. 2014). The results of this trial show that, at least in animals that show clinical signs of poisoning and recovered, this plant poisoning may cause embryonic deaths and abortions. In the latter, the autolysis observed in the fetuses suggests that the abortion occurred because of fetal death. It is probable that embryonic losses and abortions occur because the embryo and the fetus are more susceptible to the monofluoroacetate (MFA) than adult goats. Therefore, in non-lethal poisoning in pregnant goats, the recovery of the dam may be followed by embryonic loss or abortion.

Abortions and embryonic losses caused by the consumption of MFA-containing plants had not been previously reported. One of the characteristics of sudden deaths caused by MFA-containing plants is that it is very unlikely that the animals recover; however, in the intoxication by *Amorimia* spp. it is reported the recovery of up to 50% of the affected animals (Medeiros et al. 2002). It is probable that this relatively low lethality is due to the low concentrations of MFA in *Amorimia* spp. (0.0007%-0.02%) (Lee et al. 2012). In most cases of poisoning by *Palicourea* spp., which contains larger quantities of MFA (0.21-0.24% for *P. marcgravii* and 0.09% in *P. aeneofusca*) (Lee et al. 2012), the animals do not recover. They died after showing clinical signs for a few minutes or may be found dead without presenting any clinical manifestation (Tokarnia et al. 2012).

Another mechanism of abortion is observed in poisoning by prussic acid contained in *Pinus ponderosa*, which causes a premature birth induced because of the alteration of the placental circulation and fetal hypoxia (Christenson et al. 1993). This process is apparently also the cause of the abortion by *Aspidosperma pyrifolium* (Medeiros et al. 2004). In contrast with the autolysis observed in the fetuses aborted by the consumption of *A. septentrionalis*, in cases of premature birth there is no autolysis of the fetuses.

Embryonic death was observed in all goats that received the plant during embryogenesis, before 36 days of gestation; however, only 5 of the 8 goats that ingested the plant during the fetal period aborted. The high rate of embryonic death may be due to the higher sensitivity of the embryo than the fetus to the MFA. The embryo is more susceptible than the fetus to the environmental or genetic agents and the susceptibility of the fetus decreases with the age, being more susceptible during organogenesis (Bernardi 2002, Sinowatz 2010).

CONCLUSION

It is concluded that *Amorimia septentrionalis* is an embryotoxic and fetotoxic plant, which may cause embryonic death and abortion in goats in the Brazilian semi-arid region. It is suggested that the embryonic death or abortion occur when the goats ingest non-lethal doses of MFA, that kills the embryo or the fetus, which are more susceptible to MFA than their dams.

Acknowledgements.- This research was funded by the National Institute of Science and Technology (INCT) for the Control of Poisoning by Plants, grant CNPq 573534/2008-0.

Conflict of interest.- The authors declare that they do not have any conflict of interest.

REFERENCES

- Albuquerque S.S.C., Rocha B.P., Almeida V.M., Oliveira J.S., Riet-Correa F, Lee S.T., Neto J.E. & Mendonça F.S. 2014. Fibrose cardíaca associada à intoxicação por *Amorimia septentrionalis* em bovinos. *Pesq. Vet. Bras.* 34:433-437.
- Bernardi M.M. 2002. Exposição aos medicamentos durante o período perinatal, p.692-699. In: Spinosa H.S., Gorniak S.L. & Bernardi M.M. (Eds), *Farmacologia Aplicada à Medicina Veterinária*. 3ª ed. Guanabara Koogan, Rio de Janeiro, RJ. 752p.
- Camargo M.E. 1974. Introdução as técnicas de imunofluorescência. *Revta Bras. Patol. Clín.* 10:143-171.
- Christenson L.K., Short R.E., Farley D.B. & Ford S.P. 1993. Effects of ingestion of pine needles (*Pinus ponderosa*) by late pregnant beef cows on potential sensitive Caz+ channel activity of caruncular arteries. *J. Reprod. Fertil.* 98:301-306.
- Dantas A.F.M., Riet-Correa F, Medeiros R.M.T., Lopes J.R., Gardner D.R., Panter K. & Mota R.A. 2012. Embryonic death in goats caused by the ingestion of *Mimosa tenuiflora*. *Toxicol.* 59:555-557.
- Dubey J.P. 1998. Toxoplasmosis, sarcocystosis, isosporosis, and cyclosporiasis. In: Palmer S.R., Soulsby E.J.L., Simpson D.J.H. (Eds), *Zoonosis*. Oxford University Press, Oxford, p.579-697.
- Lee S.T., Cook D., Riet-Correa F, Pfister J.A., Anderson W.R., Lima F.G. & Gardner D.R. 2012. Detection of monofluoroacetate in *Palicourea* and *Amorimia* species. *Toxicol.* 60:791-796.
- Medeiros R.M.T., Geraldo Neto S.A., Barbosa R.C., Lima E.F. & Riet-Correa F. 2002. Sudden death caused by *Mascagnia rigida* in cattle in Paraíba, Northeastern Brazil. *Vet. Human Toxicol.* 44:286-288.
- Medeiros R.M.T., Neto S.A.G., Riet-Correa F, Schild A.L. & Sousa N.L. 2004. Mortalidade embrionária e abortos em caprinos causados por *Aspidosperma pyrifolium*. *Pesq. Vet. Bras.* 24:42-43.
- Pessoa C.R.M., Medeiros R.M.T. & Riet-Correa F. 2013. Importância econômica, epidemiologia e controle das intoxicações por plantas no Brasil. *Pesq. Vet. Bras.* 33:752-758.
- Pimentel L.A., Riet-Correa F, Gardner D., Panter K.E., Dantas A.F.M., Medeiros R.M.T., Mota R.A. & Araújo J.A.S. 2007. *Mimosa tenuiflora* as a cause of malformations in ruminants in the northeastern Brazilian semiarid rangelands. *Vet. Pathol.* 44:928-931.
- Reis S.D.S., Oliveira R.S., Marcelino S.A.C., Macêdo J.T.S.A., Riet-Correa F, Pimentel L.A. & Pedroso P.M.O. 2016. Congenital malformations and other reproductive losses in goats due to poisoning by *Poincianella pyramidalis* (Tul.) L.P. Queiroz (= *Caesalpinia pyramidalis* Tul.). *Toxicol.* 118:91-94.
- Riet-Correa F, Medeiros R.M. & Schild A.L. 2011. A review of poisonous plants that cause reproductive failure and malformations in the ruminants of Brazil. *J. Appl. Toxicol.* 32:245-254.
- Sinowatz F. 2010. Teratology, p.339-382 In: Hyttel P., Sinowatz F. & Vejlsted M. (Eds), *Essential of Domestic Animal Embryology*. Elsevier, China.
- Tokarnia C.H., Brito M.F., Barbosa J.D., Döbereiner J. & Peixoto P.V. 2012. *Plantas Tóxicas do Brasil*. 2ª ed. Helianthus, Rio de Janeiro. 586p.
- Vasconcelos J.S., Riet-Correa F, Dantas A.F.M., Medeiros R.M.T. & Dantas A.J.A. 2008. Intoxicação por *Mascagnia rigida* (Malpighiaceae) em ovinos e caprinos. *Pesq. Vet. Bras.* 28:521-526.